**Morgagnian cataract**



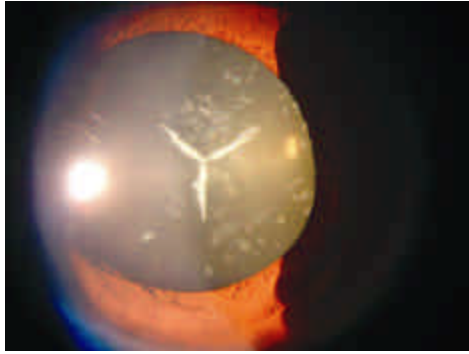

**Sutural and blue dot cataract**



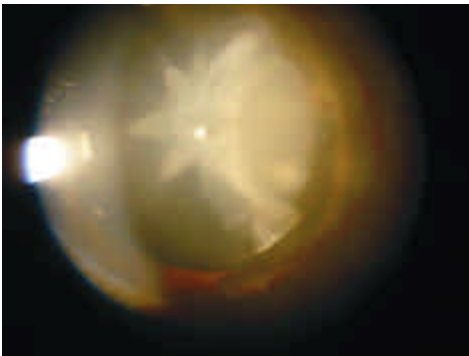

**Traumatic Rosette cataract**



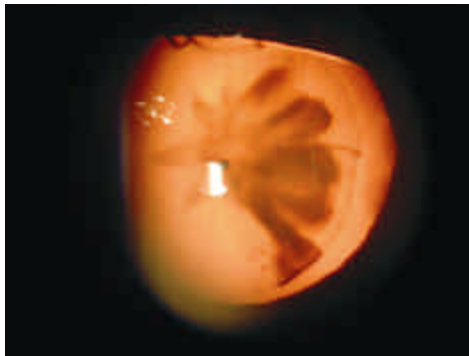

**Traumatic Rosette cataract against red fundal glow**